



6-2017

Histiocytic sarcoma of the flax cerebri with Distant metastasis

Ateeque Ahmed Khan

Civil Hospital & Dow University of Health Sciences (DUHS), Karachi, Pakistan

Mahnour Hafeez

Civil Hospital & Dow University of Health Sciences (DUHS), Karachi, Pakistan.

Follow this and additional works at: <http://ecommons.aku.edu/pjns>

 Part of the [Neurology Commons](#)

Recommended Citation

Ahmed Khan, Ateeque and Hafeez, Mahnour (2017) "Histiocytic sarcoma of the flax cerebri with Distant metastasis," *Pakistan Journal of Neurological Sciences (PJNS)*: Vol. 12 : Iss. 2 , Article 9.

Available at: <http://ecommons.aku.edu/pjns/vol12/iss2/9>

HISTIOCYTIC SARCOMA OF THE FALX CEREBRI WITH DISTANT METASTASIS

Dr. Ateeque Ahmed Khan¹ MCPS, FCPS; Consultant & Professor ; Dr. Mahnoor Hafeez² Resident PGY-IV;

^{1,2}Department of Radiology, Civil Hospital & Dow University of Health Sciences (DUHS), Karachi, Pakistan

Corresponding to: Dr. Mahnoor Hafeez; Resident PGY-IV, Department of Radiology, Civil Hospital & Dow University of Health Sciences (DUHS), Karachi, Pakistan **Email:** mahnoor.hafeez@yahoo.com

Date of submission: November 28, 2016 **Date of revision:** February 11, 2017 **Date of acceptance:** February 15, 2017

ABSTRACT:

Histiocytic Sarcoma is an extremely rare CNS tumor and to the best of authors' knowledge, the extra-axial CNS histiocytic Sarcoma involving Falx Cerebri in the humans has not been described earlier in the literature. We report an unusual case of 22 year old male who presented to the Civil Hospital with symptoms of chronic headache and bilateral lower limb weakness. His MRI Brain showed an aggressive heterogeneously enhancing extra-axial falx tumor with trans-calvarial invasion seen on interim CT scan and demonstration of distant metastases after resection and craniectomy. The immune-histochemical analysis was strongly positive CD68 and S-100 signifying Histiocytic Sarcoma.

KEY WORDS:

Histiocytic Sarcoma, CNS, Falx cerebri, craniectomy, trans-calvarial invasion.

INTRODUCTION:

Histiocytic sarcoma is a rare, lympho-hematopoietic malignant neoplasm composed of mature tissue histiocytes. It can occur at any age, from infancy to adulthood. The most frequently involved organs are the skin, lymph nodes, and intestinal tract. Involvement of the central nervous system (CNS) as either a part of a systemic disease or as a primary lesion has rarely been described so far¹. We present the imaging features and manifestations of Biopsy proven Histiocytic Sarcoma of the Falx cerebri in this case.

CASE REPORT:

A 22 year old male presented to the Civil Hospital in June 2016 with symptoms of chronic headache and bilateral lower limb weakness for last 1 month. There were no known co-morbidities. There was hypertonia with positive Babinski sign and power was 3/5 on average in all muscle compartments of lower limbs.

Magnetic resonance imaging of the Brain was performed on GE Health Care Signa HDxt 1.5 Tesla Scanner which revealed 11x7 cm aggressive heterogeneously enhancing extra-axial anterior falx mass with extensive peri-lesional vasogenic edema (Fig.1). The initial differentials aroused in this patient

were aggressive falx meningioma / haemangiopericytoma. Before planning for the management, the patient was lost on follow up and presented again in September 2016 with worsening of the symptoms and new onset of seizures. The patient then underwent Contrast CT Brain (Fig.2) performed with 16 slice Toshiba Spiral CT Scanner which re-demonstrated the lesion with significant size increment and dural sino-venous thrombosis involving the superior sagittal sinus, trans-calvarial and scalp invasion.

The surgical resection of the tumor and craniectomy was done. The histo-pathological specimen examined at AKUH showed multiple irregular tan white irregular soft tissue fragments. Its microscopic sections revealed neoplastic cells arranged in sheets and nodules. The neoplastic cells are large, show abundant eosinophilic cytoplasm, pleomorphic, vesicular nuclei with variably prominent nucleoli. Multinucleated tumor cells also noted. Intervening areas show moderate to dense inflammation comprising of lymphocytes, plasma cells, neutrophils and eosinophils. Immuno-histochemical stains were performed which show that LCA is Positive & CD68 and S-100 are diffuse strong positive in the neoplastic cells. The biopsy features were consistent with Histiocytic Sarcoma. He later on developed severe malaise, cachexia, altered level of consciousness.

The interim CT scan performed in February 2017 showed no recurrence with post-operative subdural collection measuring 1.7cm in depth (Fig.3), extending into falx under the 6.0x5.5cm post-surgical parietal defect; the liver was enlarged in size measuring 19.2cm with multiple hypodense lesions seen in both lobes of the liver, largest measuring 1.5x1.0cm in segment VIII of liver; in keeping with distant hepatic metastases (Fig.4). The patient was referred to Oncology for induction of chemotherapy.

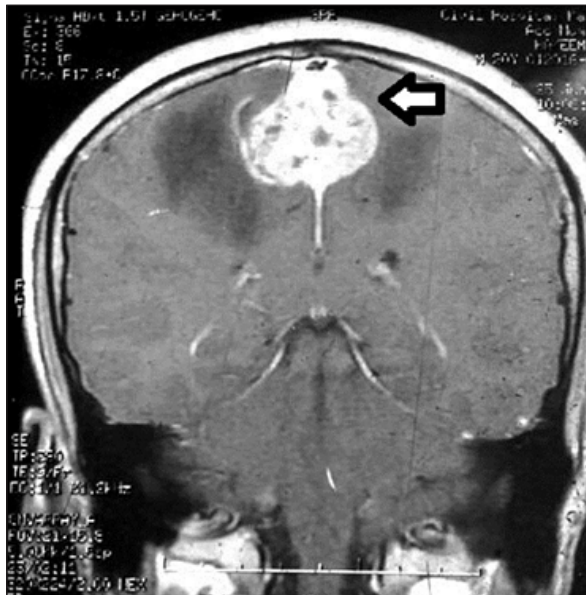

Figure 1:
Coronal MRI Brain Contrast showing Falx lesion with peri-lesional edema (arrow)



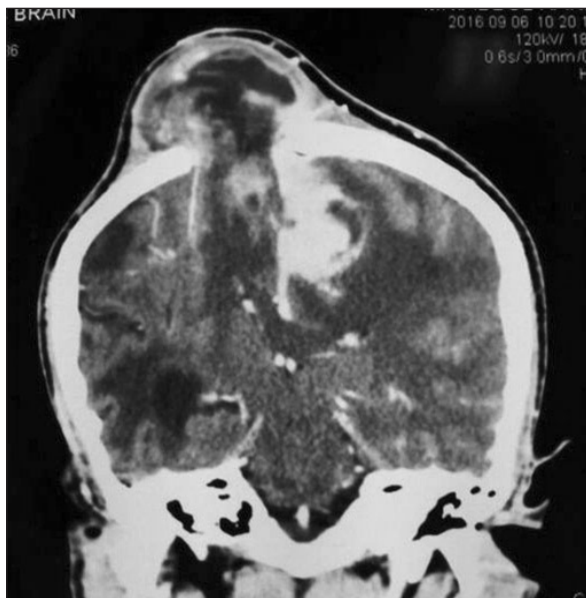

Figure 2:
Coronal CT Brain showing trans-calvarial invasion of the Dural tumor.

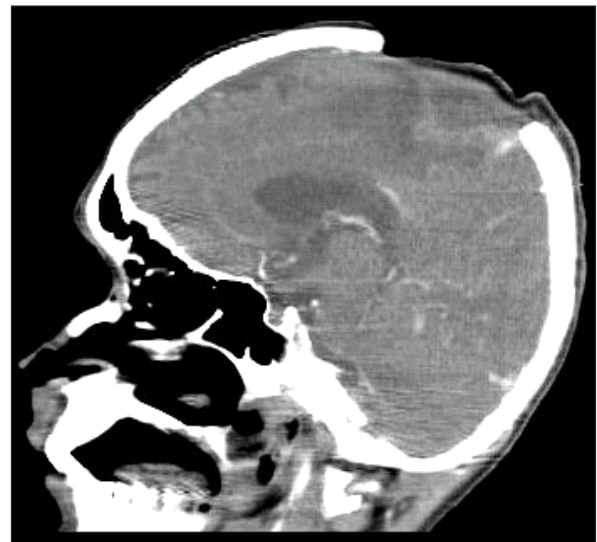

Figure 3:
Sagittal CT Brain showing subdural collection



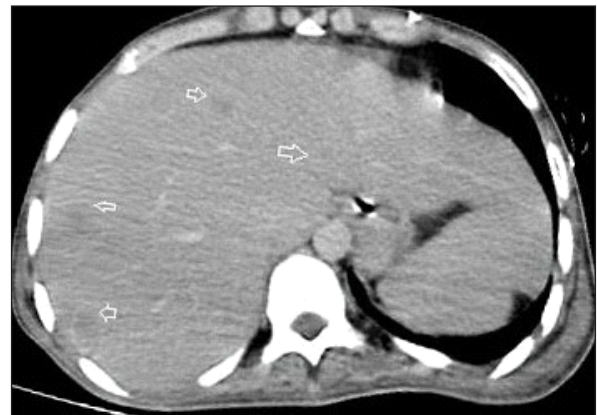

Figure 4:
Axial Contrast CT Abdomen showing liver metastases (white arrows)

DISCUSSION:

Histiocytic sarcoma (HS) is a rare neoplasm composed of tumor cells derived from the monocyte/macrophage lineage. HS has been reported in association with a number of hematological malignancies, including Acute Lymphoblastic Leukemia (ALL) 2. Chalasani S. et al reported a case of 44 years old male, presented with unsteadiness, loss of balance, and left-sided weakness of 2 weeks². He underwent CT and MRI scan of the brain that showed two intra-axial enhancing lesions: one in the corpus callosum of 3.5 cm, and the other adjacent to the right lateral ventricle of 2.6 cm, both associated with vasogenic edema. His previous history revealed that he had been diagnosed with ALL with cerebrospinal fluid (CSF) involvement 16 years prior.

Diagnosis of HS requires the presence of histiocytic markers and the systematic exclusion of markers of other cell lineages. Primary HS central nervous system tumors are aggressive and generally have poor outcomes.

So H and his colleagues³ in 2015 described a patient with primary CNS histiocytic sarcoma involving the cerebral hemisphere and spinal cord, who had been initially misdiagnosed as demyelinating disease. Two biopsies were necessary before a correct diagnosis was made. A histologic examination showed bizarre shaped histiocytes with larger nuclei and nuclear atypia. The cells were positive for CD68, CD163, and S-100 protein.

In 2013, Pérez-Ruiz E et al⁴ presented case of 41-year-old Caucasian woman with no previous history of disease who started with systemic symptoms such as headache and chills. Magnetic resonance imaging with gadolinium contrast of the brain suggested a 1.5×2cm meningeal mass in the temporal lobe with a non-uniform vasogenic edema. The histological findings revealed a histiocytic sarcoma- comparable to our case, however our case showed the site of tumor at falx.

Devic P et al⁵ reported a case of 43-year-old patient in the International Journal of Medicine who had complains of progressive ataxia, headache and altered general status lasting for 3 weeks. Brain magnetic resonance imaging (MRI) showed T2 hyperintense multifocal lesions involving corpus callosum, right middle cerebellar peduncle, right periventricular white matter, cervical and dorsal spinal cord with homogeneous gadolinium enhancement in T1 post contrast sequence.

CNS histiocytic sarcoma is an extremely rare and severe disease and should be suspected when facing rapidly evolving neurological manifestations⁶. There is no consensus on the most appropriate treatment because of the lack of data and limited number of reported cases.

CONCLUSION:

Involvement of the central nervous system in HS is

rare and is usually aggressive. Its rarity can easily lead to a misdiagnosis. Brain biopsy with immunophenotypic study is the only way to confirm the diagnosis and should not be delayed. To the best of authors' knowledge, the extra-axial CNS histiocytic Sarcoma involving Falx Cerebri has not been described earlier in the literature.

REFERENCES:

1. Laviv Y, Zagzag D, Fichman-Horn S, Michowitz S. Primary central nervous system histiocytic sarcoma. *Brain tumor pathology*. 2013 Jul 1;30(3):192-5.
2. Chalasani S, Hennick MR, Hocking WG, Shaw GR, Lawler B. Unusual presentation of a rare cancer: histiocytic sarcoma in the brain 16 years after treatment for acute lymphoblastic leukemia. *Clinical medicine & research*. 2013 Feb 1;11(1):31-5.
3. So H, Kim SA, Yoon DH, Khang SK, Hwang J, Suh CH, Suh C. Primary histiocytic sarcoma of the central nervous system. *Cancer research and treatment: official journal of Korean Cancer Association*. 2015 Apr;47(2):322.
4. Pérez-Ruiz E, Delgado M, Sanz A, Gil AM, Domínguez AR. Primary leptomeningeal histiocytic sarcoma in a patient with a good outcome: a case report and review of the literature. *Journal of medical case reports*. 2013 May 13;7(1):127.
5. Devic P, Androdias-Condemine G, Streichenberger N, Berger F, Honnorat J, Broussolle E, Thobois S. Histiocytic sarcoma of the central nervous system: a challenging diagnosis. *QJM*. 2010 Dec 24;hcq244.
6. Moulignier A, Mikol J, Heran F, Galicier L. Isolated cranial nerve palsies may point to primary histiocytic sarcoma. *BMJ case reports*. 2014 Aug 14;2014:bcr2014204663.

Conflict of interest: Author declares no conflict of interest.
Funding disclosure: Nil

Author's contribution:

Ateeque Ahmed Khan; data collection, data analysis, manuscript writing, manuscript review
Mahnoor Hafeez; data collection, data analysis, manuscript writing, manuscript review